



OPEN ACCESS

Zika virus infection in the returning traveller: what every neurologist should know

Sonja Emily Leonhard,¹ Suzannah Lant,² Bart C Jacobs,³
Annelies Wilder-Smith,⁴ Maria Lucia Brito Ferreira,⁵ Tom Solomon,^{2,6,7}
Hugh John Willison⁸

¹Department of Neurology, Erasmus MC, University Medical Center, Rotterdam, The Netherlands

²Institute of Infection and Global Health, The University of Liverpool, Liverpool, UK

³Department of Neurology and Immunology, Erasmus MC, University Medical Center, Rotterdam, The Netherlands

⁴Unit of Epidemiology and Global Health, Department of Public Health and Clinical Medicine, Umeå University, Umeå, Sweden

⁵Department of Neurology, Hospital da Restauração, Recife, Brazil

⁶National Institute for Health Research Health Protection Research Unit in Emerging and Zoonotic Infections, University of Liverpool, Liverpool, UK

⁷Department of Neurology, Walton Centre NHS Foundation Trust, Liverpool, UK

⁸Department of Neurology and Institute of Infection, Immunity and Inflammation, University of Glasgow, Glasgow, UK

Correspondence to

Dr Hugh John Willison, Department of Neurology and Institute of Infection, Immunity and Inflammation, University of Glasgow, Glasgow G12 8QQ, UK; Hugh.Willison@glasgow.ac.uk

SEL and SL contributed equally.

Received 12 January 2018

Revised 1 March 2018

Accepted 18 March 2018

Published Online First

4 April 2018

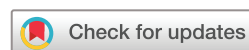

To cite: Leonhard SE, Lant S, Jacobs BC, et al. *Pract Neurol* 2018;**18**:271–277.

ABSTRACT

Zika virus has been associated with a wide range of neurological complications. Neurologists in areas without current active transmission of the virus may be confronted with Zika-associated neurological disease, as a large number of returning travellers with Zika virus infection have been reported and the virus continues to spread to previously unaffected regions. This review provides an overview of Zika virus-associated neurological disease and aims to support neurologists who may encounter patients returning from endemic areas.

INTRODUCTION

The exponential increase in travelling has major consequences for the epidemiology of infectious and postinfectious disease, constituting a global public health challenge.¹ The most recent example of this is the Zika virus (ZIKV) epidemic in Latin America that has now spread to 84 countries globally and has been associated with severe neurological sequelae, including microcephaly, Guillain-Barré syndrome (GBS) and central nervous system (CNS) disorders.² Regions without active transmission, including Europe, East Asia and North America, should still be on high alert, as large numbers of returning travellers with ZIKV infection have been reported and parts of these regions are predicted to be at risk for active viral transmission during the summer months.^{3–5} This review aims to support neurologists who may see travellers with neurological complications returning from ZIKV endemic areas.

Transmission

ZIKV is an enveloped positive-strand RNA member of the *Flavivirus* genus

in the *Flaviviridae* family. Other flaviviruses include dengue, yellow fever, West Nile virus and Japanese encephalitis virus, many of which are associated with neurological disease.⁶ Like these viruses, ZIKV is principally transmitted by a mosquito bite and is thus described as an arthropodborne virus or ‘arbovirus’. Its most prolific vector is the *Aedes aegypti* mosquito, which transmits the virus between humans and is widespread in tropical regions globally (figure 1). Other *Aedes* mosquitos that populate more temperate regions, such as *Aedes albopictus*, can also facilitate viral spread but do so less effectively.⁷

Direct transmission between humans can occur vertically from mother to fetus, via blood transfusion, and by sexual contact; the latter accounts for an estimated 1% of ZIKV cases in Europe.^{8,9} Thus, while human-to-human transmission is far less common than conventional arboviral transmission, it remains important to elicit a history of potential exposure to contacts that might have led to subsequent infection.

Geographical spread

ZIKV derives its name from the Zika forest in Uganda where it was identified in 1947. The first outbreak was reported in Micronesia in 2007, 60 years after its discovery. The link between ZIKV and neurological complications was first recognised when an epidemic in French Polynesia in 2013 was followed by a 20-fold increase in incidence of GBS cases.¹⁰ It is unclear if a change in viral strain altered its pathogenicity, or whether the high incidence of infection resulted in a noticeably large number of otherwise rare neurological manifestations. Recent data suggest a mutation in the virus’s non-structural 1



Figure 1 *Aedes* mosquito.

protein, occurring around 2013, might promote the acquisition of the virus by its mosquito vector, thus enhancing its transmission in recent epidemics.¹¹

Cases were next reported in Brazil in early 2015, where the virus went on to affect an estimated 0.5–1.5 million people. During these months, there were alarming increases of reported microcephaly and GBS cases, prompting the WHO to declare ZIKV a Public Health Emergency of International Concern on 1 February 2016. The virus has since spread to a further 84 countries in the Americas, Africa and Asia, including 225 cases through presumed local mosquito-borne transmission in Southern states of the USA.²

Despite the decreasing trend of ZIKV infection in the Americas in 2017, the global health community advocates vigilance as it is unclear where and when the next outbreak will take place. Models predict that South and Southeast Asia and Oceania are at high risk for future outbreaks, with seasonal transmission

Box 1 Useful links

- ▶ Public Health England <https://www.gov.uk/government/collections/zika-virus-zikv-clinical-and-travel-guidance>.
- ▶ WHO <http://www.who.int/emergencies/zika-virus/en/>.
- ▶ Centers for Disease Control and Prevention <https://www.cdc.gov/zika/>.
- ▶ European Centre for Disease Prevention and Control <https://ecdc.europa.eu/en/zika-virus-infection>.
- ▶ The National Travel Health Network and Centre <https://travelhealthpro.org.uk/countries>.

a possible threat in southern parts of North America, China and Europe^{3 4} (figure 2).

While there has been no local spread reported in Europe and transmission has ceased in North America, there have been approximately 2130 travel-imported cases in Europe and around 5500 travel-imported cases in the USA since the start of the Brazilian epidemic.^{12 13} In clinical practice, suspicion of ZIKV or related arboviral infections, including dengue and chikungunya virus, should be high in anyone returning from—or in close contact with people returning from—endemic areas. We recommend checking the websites of Public Health England, WHO, National Travel Health Network and Centre, Centers for Disease Control and Prevention, or European Centre for Disease Prevention and Control for the latest updates regarding ZIKV spread and travel advice (box 1).

Systemic symptoms

ZIKV has an estimated incubation period of 3–10 days and can remain asymptomatic in approximately 80%

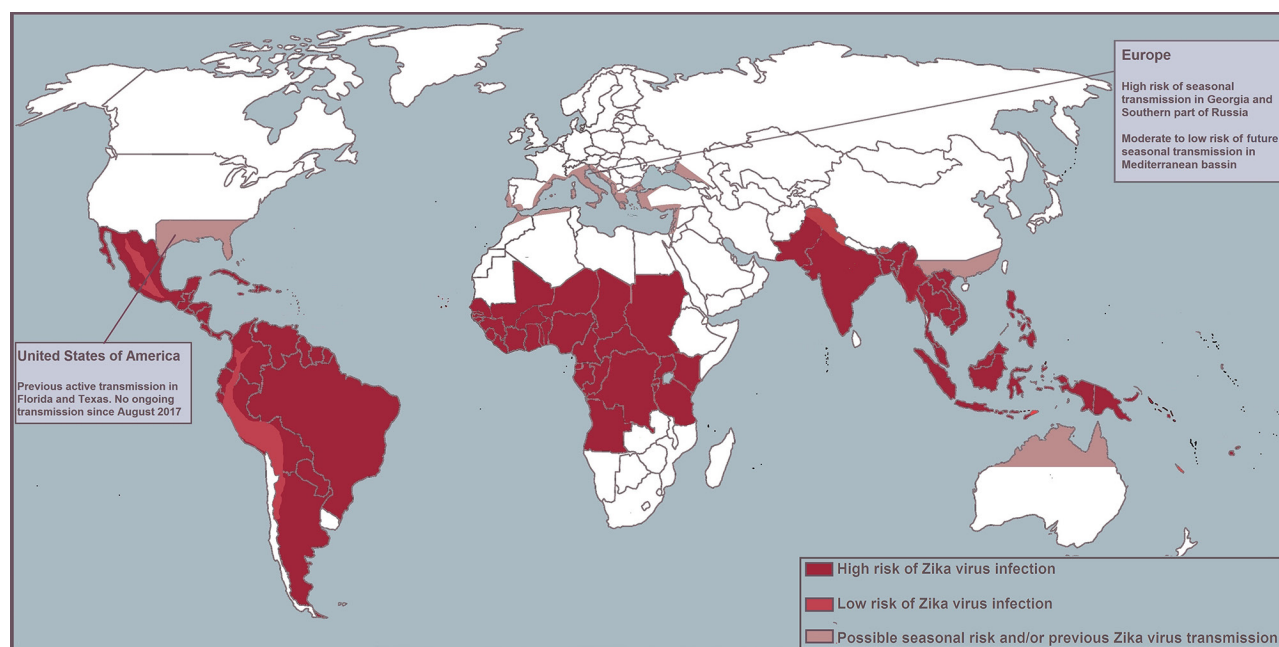

Figure 2 Map of high- and low-risk areas for infection.

Table 1 Clinical features of arboviruses

	Zika virus	Dengue virus	Chikungunya virus
Fever	++	+++	+++
Rash (maculopapular)	+++	+	++
Conjunctivitis	++	–	–
Arthralgia	++	+	+++
Myalgia	+	++	+
Headache	+	++	++
Shock	–	+	+/–
Haemorrhage	–	+	–

Reproduced from the Centers for Disease Control and Prevention.³⁹

of cases.¹⁴ Therefore, the absence of a febrile illness history does not exclude the diagnosis. Symptomatic infection is characterised by fever, rash, non-purulent conjunctivitis and arthralgia lasting up to a week, but may often also present as only a rash without fever or other accompanying signs and symptoms.¹⁴ These symptoms resemble those of other vectorborne viruses such as dengue and chikungunya virus, although a mild disease course with conjunctivitis is more specific for ZIKV (table 1). As such, it is the neurological features, rather than the systemic ones, that are the main cause of disability and death.

NEUROLOGICAL COMPLICATIONS OF ZIKV IN THE ADULT

ZIKV is known to be neurotropic: in neural progenitor cells infection it halts proliferation and may induce cell death, which is the likely disease mechanism of ZIKV-related microcephaly cases.^{15 16} Beyond congenital Zika, direct viral invasion as well as a para-infective or postinfective autoimmune response may contribute to pathogenesis. Box 2 lists the wide range of neurological problems associated with acute ZIKV infection.¹⁷

As such, any traveller returning from an area with ZIKV transmission, or with a sexual partner who has

Box 3 Guillain-Barré syndrome in a returning traveller⁴⁰

A 60-year-old woman who had returned to the Netherlands from Suriname 10 days before presented with diarrhoea, low-grade fever, nausea and vomiting, and an unsteady gait. Over 4 days, she developed bilateral facial palsy, symmetrical paresis of all limbs and distal hypoaesthesia with low to absent tendon reflexes. Cerebrospinal fluid (CSF) had a normal cell count and increased protein concentration; electrophysiology showed signs of a demyelinating polyneuropathy. Her urine and blood were positive for Zika virus (ZIKV) RNA, and serology for other recent infections associated with Guillain-Barré syndrome (GBS) was negative. She received a 5-day course of intravenous immunoglobulin (0.4 g/L daily). At 1-year follow-up she was limited in her daily activities by fatigue and minor weakness in the legs but could walk without aid and had returned to part-time work.

returned from such an area, who develops an acute neurological illness should be screened for ZIKV infection. Other cocirculating arboviruses should also be considered, such as chikungunya and dengue virus, which have been linked to neurological complications.^{6 17}

Guillain-Barré syndrome

Since the start of the global ZIKV epidemic, 23 countries have reported an increased incidence in GBS in parallel with the rising incidence of ZIKV infection. An association between GBS and ZIKV was first established in a case-control study in French Polynesia and many case reports and series have since substantially linked ZIKV and GBS.^{2 10 18} Although there is no proven causality, the most likely explanation is that ZIKV infection can trigger GBS. ZIKV is not being currently actively being transmitted in Europe, but neurologists may well be confronted with GBS cases following patient travel to areas with ongoing ZIKV transmission (box 3).

GBS is an acute polyradiculoneuropathy and its classic form is characterised by a rapidly progressive symmetrical weakness of muscles in legs and arms with sensory symptoms and reduced tendon reflexes.¹⁹ However, the clinical presentation, disease progression and outcome may vary extensively between patients, complicating the diagnosis and treatment. Several variants of GBS have been identified, including the pure motor and paraparetic variants and the Miller Fisher syndrome, characterised by ophthalmoplegia, ataxia and areflexia. Two-thirds of GBS cases report symptoms of an infective disease in the month before disease onset, and several pathogens have been associated with GBS, including *Campylobacter jejuni*, cytomegalovirus, hepatitis E virus, *Mycoplasma pneumoniae*

Box 2 Neurological conditions associated with Zika

- ▶ Congenital Zika syndrome.
- ▶ Peripheral nervous system*:
 - Guillain-Barré syndrome.
 - Chronic inflammatory demyelinating polyneuropathy.
 - Acute transient polyneuritis.
- ▶ Central nervous system*:
 - (Meningo)encephalitis.
 - Myelitis.
 - Acute disseminated encephalomyelitis (ADEM).
 - Encephalopathy.

*There have also been some cases of combined central and peripheral disease.¹⁷

and Epstein-Barr virus. ZIKV is the latest pathogen to be added to this list. The current paradigm is that in GBS the preceding infection triggers an immune response that causes nerve injury. This has been best described in cases with preceding *C. jejuni* infection in which there is carbohydrate mimicry between lipo-oligosaccharides on *C. jejuni* and gangliosides on human peripheral nerves and cross-reactive antibodies to these structures.²⁰ Some antibodies are associated with clinical variants or electrophysiological subtypes of GBS, reflecting in part the distribution of gangliosides in peripheral nerves. For instance, the ganglioside GM1 is predominantly present on axons and the presence of antibodies to GM1 is associated with the pure motor and axonal forms of GBS.²¹ It is not yet clear how ZIKV (and viral infections in general) can lead to GBS and no particular autoantibody biomarkers that aid in diagnosis have been identified. ZIKV might cause nerve damage by direct infection, as some patients have reported onset of GBS shortly after or even concurrent with infective symptoms, and many patients with GBS have ZIKV RNA in cerebrospinal fluid (CSF) or serum, indicating ongoing infection.²² However, many other reported cases have not had these features, and a recent mouse model study showed resistance of the peripheral nervous system to infection by ZIKV, indicating that an immune-mediated disease mechanism is more likely.²³

ZIKV does not seem to be associated with a specific GBS phenotype, although most cases have a sensorimotor variant with facial nerve palsy, ventilatory insufficiency and a demyelinating pattern on clinical neurophysiology. There have also been more reported cases with paraparesis and intact reflexes than expected based on previous studies.^{10 18} It is not yet clear how to interpret these data. They could be a first indication of a specific clinical phenotype of GBS, but could

also reflect the cases being labelled as GBS when in fact they result from CNS pathology. At present, there are no indications that clinicians should deviate from standard diagnostic criteria for GBS in a suspected ZIKV-related GBS case.

Other peripheral nervous system manifestations

There have been sporadic case reports linking other peripheral nerve and neuromuscular diseases to ZIKV infection, including two cases with acute onset of chronic inflammatory demyelinating polyneuropathy (CIPD), three cases of transient polyneuritis and two cases of myasthenia gravis.^{24–26} The patients with transient polyneuritis had mild distal sensory and motor symptoms that resolved within 10 days and a positive PCR test for ZIKV in serum and CSF, suggesting a self-limiting direct peripheral nerve infection by ZIKV.

It is not yet clear if these reported cases are mere coincidence or if ZIKV is indeed a causal factor but, in patients with flaccid paralysis following ZIKV infection, clinicians should consider these differential diagnoses. Furthermore, patients diagnosed with GBS after ZIKV need careful follow-up as it may transpire that they have acute-onset CIPD.²⁶

Meningitis and encephalitis

Inflammation of the meninges (meningitis) or brain parenchyma (encephalitis) may result from viral infection of the brain. There has been no robust study associating ZIKV with CNS disease. However, meningoencephalitis in the context of recent ZIKV infection following foreign travel was first reported in early 2016 when, 10 days after returning from a cruise around New Caledonia, a patient who developed focal neurological symptoms and a concurrent rash was found to have ZIKV reverse transcription (RT)-PCR positive CSF.²⁷

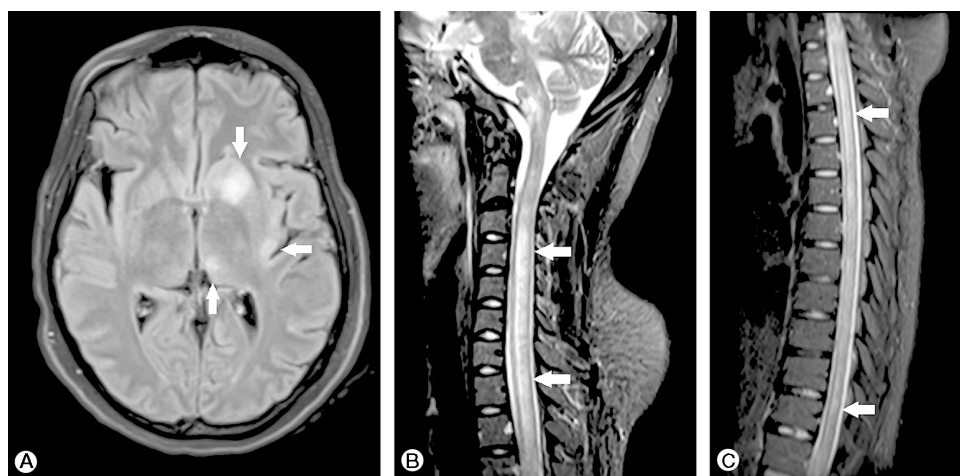

Figure 3 MR scan of brain fluid-attenuated inversion recovery (FLAIR) (A) and short tau inversion recovery (STIR) (B, C) showing asymmetrical hyperintensities affecting the left nucleocapsular region, thalamus and insula (A), and hyperintense longitudinally extensive lesions in the spinal cord. (Copyright © S Karger AG, Basel; Niemeyer et al³⁶).

ZIKV-associated encephalitis is associated with a range of clinical outcomes, from full recovery to death.^{28 29} It is not yet known whether age or a compromised immune system predispose individuals to neurological complications of ZIKV infection. There may be arboviral systemic symptoms at the time of onset of neurological symptoms, encompassing confusion; impairment of memory, attention and processing speed; seizures; and focal motor deficits. Pathological changes on electroencephalography and MRI may be either diffuse or more focal. Currently there are limited data, but by analogy with other flaviviruses, ZIKV might be expected to cause high signal intensities in the thalamus and other basal ganglia.³⁰

Myelitis

Myelitis is a spinal cord inflammation that often occurs following infection and may appear in isolation, as part of a spectrum of inflammatory nervous system pathology or in multisystem disease. Patients typically present with rapid-onset motor and sensory changes that are usually bilateral and associated with

a defined sensory level, as with transverse lesions. Autonomic dysfunction is common and CSF or MRI may give evidence of an inflammatory myelopathy.³¹

In contrast, some neurotropic viruses, particularly enteroviruses such as polio and flaviviruses such as Japanese encephalitis virus, directly attack the anterior horn cells of the spinal cord. This causes a longitudinal anterior myelitis on imaging, and a poliomyelitis-like flaccid paralysis clinically.^{31 32}

ZIKV-associated cases of myelitis appear to have elements of both transverse and anterior patterns, including evidence of motor, sensory and autonomic signs, 1–2 weeks after systemic symptom onset. Spinal cord lesions on MRI may be anterior and longitudinally extensive. Clinical improvement may follow standard treatment with corticosteroids or plasma exchange.^{17 33 34}

Acute disseminated encephalomyelitis

Acute disseminated encephalomyelitis (ADEM) is a parainfective or postinfective immunological disease associated with multifocal neurological symptoms and encephalopathy, often occurring in young adults and children as is seemingly the case with ZIKV-associated

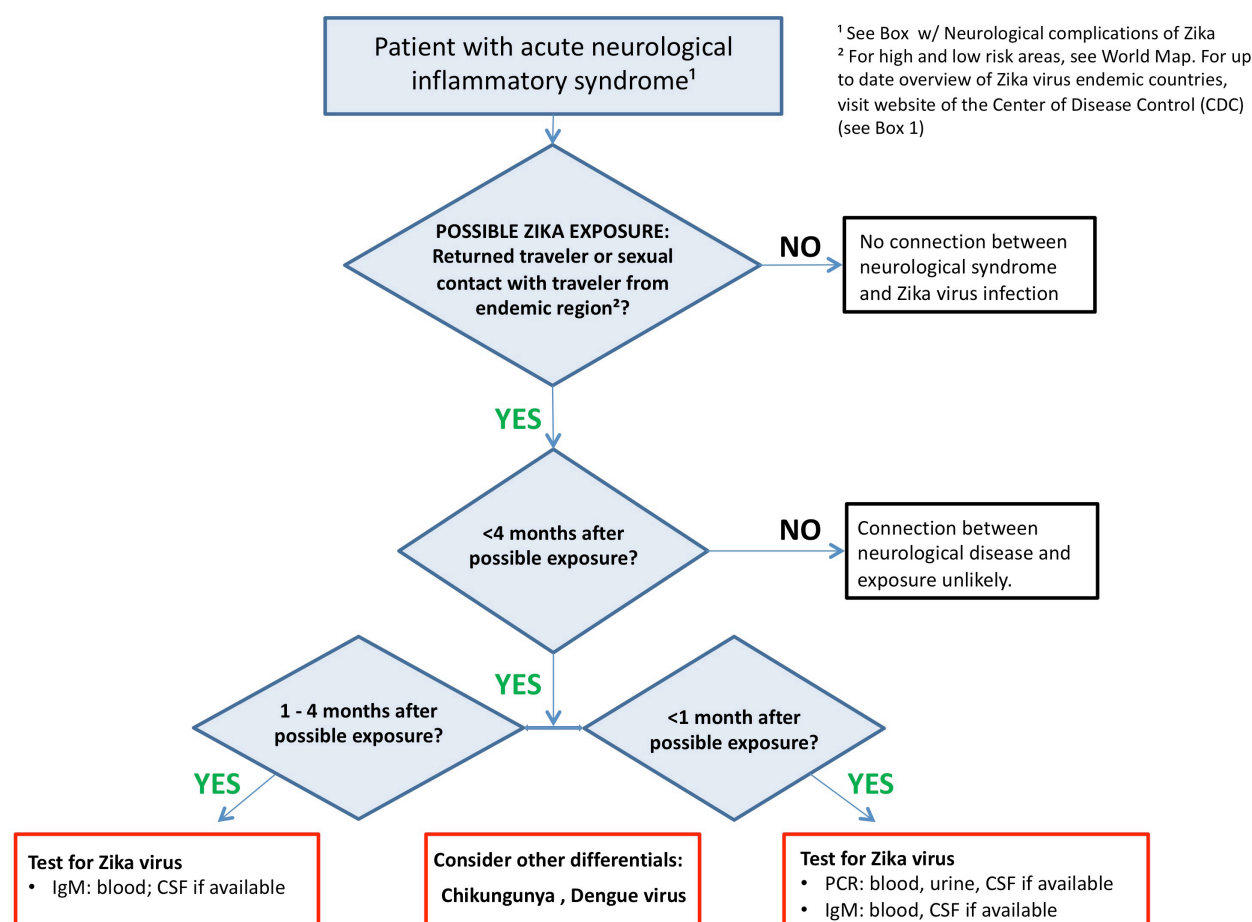

Figure 4 Algorithm for laboratory investigation of suspected Zika virus infection. CHIKV, chikungunya virus; CSF, cerebrospinal fluid; DENV, dengue virus.

ADEM. The relationship between viral infection and disease onset is heterogeneous among reported cases and there are no known ZIKV-specific clinical or MRI features (figure 3).^{35 36}

ZIKV diagnosis in neurological disease

Figure 4 gives an algorithm for laboratory investigation of suspected ZIKV infection. Recent ZIKV infection is confirmed through RT-PCR of serum, urine and CSF specimens and ZIKV IgM antibody-capture ELISA (MAC ELISA) of serum and CSF.³⁷

Reliable detection of viral RNA is possible for around 14 days in serum and urine. However, as there is a variable window of time between viral infection and neurological symptoms, PCR may well be performed when viral RNA is no longer identifiable.⁹

ZIKV-specific IgM antibody of serum or CSF can be detected from around 4 days to at least 12 weeks after exposure, although tests have poor specificity due to cross-reactivity with antibodies to other structurally similar viruses such as dengue virus.³⁷ More reliable testing for the presence of antibodies that neutralise the virus is possible with plaque reduction neutralisation testing but this goes beyond the capability of most hospital laboratories. Detection of virus or antibody in the CSF is more specific for CNS disease caused by ZIKV, than detection in serum, urine or semen only.

Drugs and vaccines against ZIKV

There is no specific antiviral treatment available for ZIKV infection. Management of systemic symptoms should be supportive and standard practice should be followed for cases of ZIKV-related neurological disease.

There are several vaccines in development and two have entered phase 1 clinical trials, although their progress is complicated by multiple factors.³⁸ Most importantly, vaccine safety must be guaranteed in pregnant women as they are the main population of interest, and the possibility of vaccine-induced GBS should be considered and prevented. It will likely take years before these vaccines are on the market.

Key points

- We advise testing for Zika virus in patients with suspected inflammatory neuropathy, unexplained myelitis or meningoencephalitis who have been in an area with local transmission or who have had sexual contact with a confirmed Zika virus case, with or without preceding viral symptoms.
- The recommended treatment in Zika virus-associated neurological disease does not differ from standard practice and there are currently no effective antiviral drugs.
- There are several vaccine candidates against Zika virus in development.

CONCLUSION

The rapid emergence of ZIKV as a potential cause of severe neurological disease has significant implications in endemic areas and beyond. Unsuspecting travellers and an abundance of potential vectors have facilitated its prolific spread, as illustrated by the number of imported cases to date and the extent of at-risk areas for future outbreaks. We advise neurologists working in areas without current active transmission of the virus to consider a preceding ZIKV infection in patients with acute inflammation of the central or peripheral nervous system returning from areas with ongoing active viral transmission, or with sexual partners who have returned from such areas. There are currently no antiviral drugs available for ZIKV and recommended treatment does not differ from standard practice.

Contributors SEL: study concept and design, acquisition of data, draft of the first manuscript and interpretation of the data, revision of the manuscript for intellectual content. SL: study concept and design, draft of the first manuscript and interpretation of the data, revision of the manuscript for intellectual content. TS, BCJ, HJW, AWS: study concept and design, revision of the manuscript for intellectual content. MLBF: acquisition of data.

Funding The study is funded by a grant from the European Union (Horizon 2020, ZikaPLAN grant agreement number 734584 to SEL, SL, TS, AWS, BCJ, MLBF and HJW) and a grant from the Wellcome Trust and UK DFID (203680/Z/16/Z to HJW), and the National Institute for Health Research (NIHR) Health Protection Research Unit in Emerging and Zoonotic Infections at the University of Liverpool (TS and SL).

Competing interests None declared.

Patient consent Obtained.

Provenance and peer review Commissioned; externally peer reviewed. This paper was reviewed by Nick Davies, London, UK, and Hadi Manji, London, UK.

Open access This is an open access article distributed in accordance with the terms of the Creative Commons Attribution (CC BY 4.0) license, which permits others to distribute, remix, adapt and build upon this work, for commercial use, provided the original work is properly cited. See: <http://creativecommons.org/licenses/by/4.0/>

© Article author(s) (or their employer(s) unless otherwise stated in the text of the article) 2018. All rights reserved. No commercial use is permitted unless otherwise expressly granted.

REFERENCES

- 1 Glaesser D, Kester J, Paulose H, *et al.* Global travel patterns: an overview. *J Travel Med* 2017;24.
- 2 World Health Organization. *Zika situation report* 10 March 2017, 2017.
- 3 Rocklöv J, Quam MB, Sudre B, *et al.* Assessing Seasonal Risks for the Introduction and Mosquito-borne Spread of Zika Virus in Europe. *EBioMedicine* 2016;9:250–6.
- 4 Teng Y, Bi D, Xie G, *et al.* Model-informed risk assessment for Zika virus outbreaks in the Asia-Pacific regions. *J Infect* 2017;74:484–91.
- 5 Massad E, Tan SH, Khan K, *et al.* Estimated Zika virus importations to Europe by travellers from Brazil. *Glob Health Action* 2016;9:31669.
- 6 Gould EA, Solomon T. Pathogenic flaviviruses. *Lancet* 2008;371:500–9.

- 7 Liu Z, Zhou T, Lai Z, *et al.* Competence of *Aedes aegypti*, *Ae. albopictus*, and *Culex quinquefasciatus* Mosquitoes as Zika Virus Vectors, China. *Emerg Infect Dis* 2017;23:1085–91.
- 8 Spiteri G, Sudre B, Septfons A, *et al.* Surveillance of Zika virus infection in the EU/EEA, June 2015 to January 2017. *Euro Surveill* 2017;22.
- 9 Paz-Bailey G, Rosenberg ES, Doyle K, *et al.* Persistence of Zika Virus in Body Fluids - Preliminary Report. *N Engl J Med* 2017 (published Online First: 2017/02/15).
- 10 Cao-Lormeau VM, Blake A, Mons S, *et al.* Guillain-Barré Syndrome outbreak associated with Zika virus infection in French Polynesia: a case-control study. *Lancet* 2016;387:1531–9.
- 11 Liu Y, Liu J, Du S, *et al.* Evolutionary enhancement of Zika virus infectivity in *Aedes aegypti* mosquitoes. *Nature* 2017;545:482–6.
- 12 European Centre for Disease Prevention and Control. *Rapid Risk Assessment, Zika virus disease epidemic, 4 April 2017*, 2017.
- 13 . Centers for Disease Control and Prevention. <https://www.cdc.gov/zika/reporting/case-counts.html>
- 14 Musso D, Gubler DJ. Zika Virus. *Clin Microbiol Rev* 2016;29:487–524.
- 15 Mlakar J, Korva M, Tul N, *et al.* Zika Virus Associated with Microcephaly. *N Engl J Med* 2016;374:951–8.
- 16 Tang H, Hammack C, Ogden SC, *et al.* Zika Virus Infects Human Cortical Neural Progenitors and Attenuates Their Growth. *Cell Stem Cell* 2016;18:587–90.
- 17 Mehta R, Soares CN, Medialdea-Carrera R, *et al.* The spectrum of neurological disease associated with Zika and chikungunya viruses in adults in Rio de Janeiro, Brazil: A case series. *PLoS Negl Trop Dis* 2018;12:e0006212.
- 18 Nascimento OJM, da Silva IRF. Guillain-Barré syndrome and Zika virus outbreaks. *Curr Opin Neurol* 2017;30:500–7.
- 19 Willison HJ, Jacobs BC, van Doorn PA. Guillain-Barré syndrome. *Lancet* 2016;388:717–27.
- 20 Yuki N, Susuki K, Koga M, *et al.* Carbohydrate mimicry between human ganglioside GM1 and *Campylobacter jejuni* lipooligosaccharide causes Guillain-Barre syndrome. *Proc Natl Acad Sci U S A* 2004;101:11404–9.
- 21 Willison HJ, Yuki N. Peripheral neuropathies and anti-glycolipid antibodies. *Brain* 2002;125(Pt 12):2591–625.
- 22 Parra B, Lizarazo J, Jiménez-Arango JA, *et al.* Guillain-Barré Syndrome Associated with Zika Virus Infection in Colombia. *N Engl J Med* 2016;375:1513–23.
- 23 Cumberworth SL, Barrie JA, Cunningham ME, *et al.* Zika virus tropism and interactions in myelinating neural cell cultures: CNS cells and myelin are preferentially affected. *Acta Neuropathol Commun* 2017;5:50.
- 24 Nascimento OJM, Frontera JA, Amtrano DA, *et al.* Zika virus infection-associated acute transient polyneuritis. *Neurology* 2017;88:2330–32.
- 25 Molko N, Simon O, Guyon D, *et al.* Zika virus infection and myasthenia gravis: report of 2 cases. *Neurology* 2017;88:1097–8.
- 26 Leonhard SE, Munts AG, van der Eijk AA, *et al.* Acute-onset chronic inflammatory demyelinating polyneuropathy after Zika virus infection. *J Neurol Neurosurg Psychiatry* 2017;jnnp-2017-317346.
- 27 Carteaux G, Maquart M, Bedet A, *et al.* Zika Virus Associated with Meningoencephalitis. *N Engl J Med* 2016;374:1595–6.
- 28 Soares CN, Brasil P, Carrera RM, *et al.* Fatal encephalitis associated with Zika virus infection in an adult. *J Clin Virol* 2016;83:63–5.
- 29 Nicastrì E, Castilletti C, Balestra P, *et al.* Zika Virus Infection in the Central Nervous System and Female Genital Tract. *Emerg Infect Dis* 2016;22:2228–30.
- 30 Solomon T. Flavivirus encephalitis. *N Engl J Med* 2004;351:370–8.
- 31 Kaplin AI, Krishnan C, Deshpande DM, *et al.* Diagnosis and management of acute myelopathies. *Neurologist* 2005;11:2–18.
- 32 Solomon T, Kneen R, Dung NM, *et al.* Poliomyelitis-like illness due to Japanese encephalitis virus. *Lancet* 1998;351:1094–7.
- 33 Mécharles S, Herrmann C, Poullain P, *et al.* Acute myelitis due to Zika virus infection. *Lancet* 2016;387:1481.
- 34 Palacios E, Clavijo-Prado C, Ruiz A, *et al.* Longitudinal extensive transverse myelitis and Zika virus: A diagnostic challenge in a hospital in Colombia. *Neurologia* 2016 (published Online First: 2016/10/26).
- 35 Roth W, Tyshkov C, Thakur K, *et al.* Encephalomyelitis Following Definitive Zika Virus Infection. *Neurol Neuroimmunol Neuroinflamm* 2017;4:e349.
- 36 Niemeyer B, Niemeyer R, Borges R, *et al.* Acute Disseminated Encephalomyelitis Following Zika Virus Infection. *Eur Neurol* 2017;77(1-2):45–6.
- 37 Centers for Disease Control and Prevention. Guidance for US Laboratories Testing for Zika Virus Infection July 24 2017. 2017 <https://www.cdc.gov/zika/laboratories/lab-guidance.html>.
- 38 Durbin A, Wilder-Smith A. An update on Zika vaccine developments. *Expert Rev Vaccines* 2017;16:781–7.
- 39 Centers for Disease Control and Prevention. Zika virus - What clinicians need to know? 2016 [Clinical Outreach and Communication Activity (COCA) Call]. https://emergency.cdc.gov/coca/ppt/2016/01_26_16_zika.pdf.
- 40 van den Berg B, van den Beukel JC, Alsmas J, *et al.* [Guillain-Barré syndrome following infection with the Zika virus]. *Ned Tijdschr Geneesk* 2016;160 D155.